

7. Ben Salah I, Adékambi T, Raoult D, Drancourt M. *rpoB* sequence-based identification of *Mycobacterium avium* complex species. *Microbiology*. 2008;154:3715–23. <http://dx.doi.org/10.1099/mic.0.2008/020164-0>
8. Arrazuria R, Sevilla IA, Molina E, Pérez V, Garrido JM, Juste RA, et al. Detection of *Mycobacterium avium* subspecies in the gut-associated lymphoid tissue of slaughtered rabbits. *BMC Vet Res*. 2015;11:130. <http://dx.doi.org/10.1186/s12917-015-0445-2>
9. Gupta KB, Gupta R, Atreja A, Verma M, Vishvkarma S. Tuberculosis and nutrition. *Lung India*. 2009;26:9–16. <http://dx.doi.org/10.4103/0970-2113.45198>

Address for correspondence: Marion Hewicker-Trautwein, University of Veterinary Medicine Hannover, Department of Pathology, Bünteweg 17, 30559 Hannover, Germany; email: Marion.Hewicker-Trautwein@tiho-hannover.de

***Acetobacter indonesiensis* Pneumonia after Lung Transplantation**

Sankha S. Basu, Mary L. Delaney, Ning Li, Andrew B. Onderdonk, Lynn Bry

Author affiliation: Brigham and Women's Hospital, Boston, Massachusetts, USA

DOI: <https://doi.org/10.3201/eid2403.170409>

We report a case of *Acetobacter indonesiensis* pneumonia in a 51-year-old woman after bilateral lung transplantation. We found 2 other *A. indonesiensis* pneumonia cases reported in the literature. All 3 cases involved complex patients exposed to broad-spectrum antimicrobial drugs, suggesting that this pathogen may be opportunistic and highly drug-resistant.

A 51-year-old woman who had a medical history of hypersensitivity pneumonitis, extrinsic allergic alveolitis, and short telomere syndrome was admitted to a local hospital in Massachusetts, USA, for hypoxemic respiratory failure. The patient was transferred to the tertiary care hospital in which we practice in Boston, where she ultimately underwent a bilateral lung transplant from a high-risk donor without induction immunosuppression. The donor lungs grew group C *Streptococcus*, *Peptostreptococcus micros*, and *Candida albicans*. The native lungs were culture-negative.

The patient's postoperative hospital course was complicated by fever, leukocytosis, anemia, thrombocytopenia, and acute kidney injury. The clinical treatment team treated the patient with trimethoprim/sulfamethoxazole (TMP/SMX) and vancomycin; the latter was discontinued and piperacillin/tazobactam (14 days total) was administered after identification of *P. micros* in the donor's lungs. On postoperative day 21, 4 days after completion of her antimicrobial drug therapy, the patient continued to have respiratory symptoms, and we cultured samples from a tracheostomy suction. A Gram stain of the tracheostomy suction fluid revealed gram-variable coccobacilli. The next day, we also found 2 bronchioalveolar lavage specimens to be positive for gram-variable coccobacilli and considered them to be of the same phenotype. The patient's symptoms, along with the presence of the organism in 3 separate and sequential samples, argued against contamination.

Standard microbiological culture techniques revealed a slow-growing organism that was catalase-positive, oxidase-negative, L-pyrrolidonyl- β -naphthylamide hydrolysis-negative, and vancomycin-resistant. We did not identify the organism by using exhaustive phenotypic techniques. We sequenced 16S rRNA (online Technical Appendix Table, <https://wwwnc.cdc.gov/EID/article/24/3/17-0409-Techapp1.pdf>) and identified the organism as *Acetobacter indonesiensis*; we deposited this sequence in GenBank (accession no. KP330469). Because of the rare occurrence of this pathogen in humans (1,2), we achieved additional biochemical testing by using short- and medium-chain fatty acid analysis, which provided additional evidence supporting sequence-based identification.

At the time of the infection, the clinical microbiology laboratory at our hospital was not equipped with a matrix-assisted laser desorption/ionization time-of-flight mass spectrometry bacterial identification platform. However, this organism is not in any Food and Drug Administration-approved databases and therefore would not have been identified by using this instrumentation. Antimicrobial drug susceptibility testing using disk diffusion revealed an organism that failed to demonstrate in vitro activity to ampicillin, levofloxacin, ciprofloxacin, cephalothin, cefotetan, ceftazidime, cefepime, chloramphenicol, ertapenem, meropenem, piperacillin, aztreonam, thiosulfil/sulfamethizole, TMP/SMX, or colistin. The isolate did, however, demonstrate in vitro activity against aminoglycosides, tetracyclines, imipenem, and ceftriaxone. This drug susceptibility profile was similar to the profile found against the *A. indonesiensis* organism identified in a previously reported case (2).

Although this patient's isolate was resistant to the antimicrobial drugs she had received, her symptoms ultimately resolved. On postoperative day 33, her respiratory function had improved, and she was prescribed TMP/SMX (prophylaxis) and fluconazole at discharge.

At the time the bacteria was speciated by 16S rRNA gene sequencing, the patient's infection had already resolved. The clinical record does not document any additional antimicrobial treatments she may have received from other clinical teams, including the infectious disease, transplant, and nephrology departments. This organism appeared in 3 consecutive respiratory specimens collected when the patient's symptoms worsened and raised concerns among the attending clinical teams of potential infection with an innately drug-resistant species. However, we cannot definitively rule out the potential for colonization because a combination of factors likely led to clinical improvement in the patient. The organism was not detected in any subsequent bronchoscopies.

The genus *Acetobacter* encompasses a group of acetic acid-producing organisms that can survive at low pH, largely occupy environmental niches, are used industrially to produce acetic acid products, and are not generally thought to be human pathogens (1). Analysis of the medical literature revealed 2 other documented clinical cases of *A. indonesiensis* infection among humans (2,3). The first case involved a patient with cystic fibrosis who had undergone a recent lung transplant (2). Similar to our case-patient, the patient had undergone bilateral lung transplants and *A. indonesiensis* pneumonia subsequently developed in both after a long course of broad-spectrum antimicrobial drugs. The second case involved a child with metachromatic leukodystrophy who was found to have *A. indonesiensis* bacteremia after extensive nursing care and invasive devices, including a port catheter thought to be the source of the infection (3). As with the patient we report, the patient in that report had been treated with a 2-week course of piperacillin/tazobactam, although her initial diagnosis was bacteremia rather than pneumonia.

The case of *A. indonesiensis* human infection we report and both previous cases we found in the literature involved chronically ill patients with complex medical conditions who were exposed to a long course of broad-spectrum antimicrobial drugs. Although the source of the infecting organism in all 3 cases could not be definitively determined, the similarities between the cases raise the possibility that *A. indonesiensis* may represent a novel and emerging opportunistic and highly drug-resistant pathogen. Furthermore, the use of specific genotypic techniques such as 16S rRNA sequencing may aid in the identification of environmental organisms that are not identified by using traditional microbiological techniques.

About the Author

Dr. Basu is a Research Fellow at Brigham and Women's Hospital, Boston, Massachusetts. His primary research interests include the development and application of novel mass spectrometry platforms in the clinical and research space.

References

1. Yamada Y, Hosono R, Lisdyanti P, Widyastuti Y, Saono S, Uchimura T, et al. Identification of acetic acid bacteria isolated from Indonesian sources, especially of isolates classified in the genus *Gluconobacter*. *J Gen Appl Microbiol*. 1999;45:23–8. <http://dx.doi.org/10.2323/jgam.45.23>
2. Bittar F, Reynaud-Gaubert M, Thomas P, Boniface S, Raoult D, Rolain JM. *Acetobacter indonesiensis* pneumonia after lung transplant. *Emerg Infect Dis*. 2008;14:997–8. <http://dx.doi.org/10.3201/eid1406.071236>
3. Kohlmann R, Barenberg K, Anders A, Gatermann SG. *Acetobacter indonesiensis* bacteremia in child with metachromatic leukodystrophy. *Emerg Infect Dis*. 2016;22:1681–3. <http://dx.doi.org/10.3201/eid2209.160566>

Address for correspondence: Sankha Subhra Basu, Brigham and Women's Hospital, Department of Pathology, 75 Francis St, Boston, MA 02115, USA; email: sbasu2@partners.org

New Lineage of Lassa Virus, Togo, 2016

Shannon L.M. Whitmer,¹ Thomas Strecker,¹ Daniel Cadar,¹ Hans-Peter Dienes, Kelly Faber, Ketan Patel, Shelley M. Brown, William G. Davis, John D. Klena, Pierre E. Rollin, Jonas Schmidt-Chanasit, Elisabeth Fichet-Calvet, Bernd Noack, Petra Emmerich, Toni Rieger, Svenja Wolff, Sarah Katharina Fehling, Markus Eickmann, Jan Philipp Mengel, Tilman Schultze, Torsten Hain, William Ampofo, Kofi Bonney, Juliana Naa Dedei Aryeequaye, Bruce Ribner, Jay B. Varkey, Aneesh K. Mehta, G. Marshall Lyon III, Gerrit Kann, Philipp De Leuw, Gundolf Schuetzfort, Christoph Stephan, Ulrike Wieland, Jochen W.U. Fries, Matthias Kochanek, Colleen S. Kraft, Timo Wolf, Stuart T. Nichol, Stephan Becker,² Ute Ströher,² Stephan Günther²

Author affiliations: Centers for Disease Control and Prevention, Atlanta, Georgia, USA (S.L.M. Whitmer, K. Patel, S.M. Brown, W.G. Davis, J.D. Klena, P.E. Rollin, S.T. Nichol, U. Ströher); Philipps University, Marburg, Germany (T. Strecker, S. Wolff, S.K. Fehling, M. Eickmann, S. Becker); German Center for Infection Research (DZIF), Partner sites, Hamburg,

¹These first authors contributed equally to this article.

²These senior authors contributed equally to this article.

Acetobacter indonesiensis Pneumonia after Lung Transplantation

Technical Appendix

16S rRNA sequencing

For this analysis, the full-length 16S rRNA gene was amplified and sequenced in a set of 6 reactions to cover the entire length. All 6 sequencing reactions were successful, yielding a contig of 1,349 base pairs (Genbank accession no. KP330469). A search of the Isentio RipSeq 16S database yielded a very strong match to *Acetobacter indonesiensis* with 99.3–100% identity and 0.8% difference separating it from other species. CLSI guidelines specify identity cut-offs for members of the alpha-Proteobacteria of 0.8% separation between species, thus making it is possible to make an identity to the species level. To more accurately identify the organisms and its phylogenetic relationships with the other *Acetobacter* species, maximum likelihood tree of 16S rRNA was built by using FastTree (1). To build the phylogenetic tree (Figure 1), 16S rRNA full length sequences were collected from Ribosomal Database Project (2), including 9 *Acetobacter* species, and 2 other species as out groups and multiple sequence alignment was done by Muscle v3.8.31 (3).

Additional Biochemical Analysis

Additional biochemical analysis was pursued to confirm the identity of the organism, due to its rare occurrence in humans. Identification using long chain fatty acid analysis (Microbial Identification System (MIS), MIDI, Inc.) revealed a fatty acid profile matching most closely with *Gluconacetobacter* (*Acetobacter*) *liquifaciens* (0.483), *Acetobacter pasteurianus* (0.477) and *Acetobacter aceti* (0.368), species closely related to *Acetobacter indonesiensis* (which is not in the MIS library database). The organism was found to grow best at 30°C in tryptic soy broth. Notably, short chain fatty acid analysis of the cultured media at 48 h revealed a large chromatographic peak corresponding to acetate when the growth media was supplemented with 5% ethanol (Technical Appendix Figure 2). Antibiotic susceptibility testing was performed on

sheep's blood agar plates, as the organism failed to grow on Mueller Hinton plates (Technical Appendix Table).

References

1. Yamada Y, Hosono R, Lisdyanti P, Widyastuti Y, Saono S, Uchimura T, et al. Identification of acetic acid bacteria isolated from Indonesian sources, especially of isolates classified in the genus *Gluconobacter*. *J Gen Appl Microbiol*. 1999;45:23–8. <http://dx.doi.org/10.2323/jgam.45.23>
2. Bittar F, Reynaud-Gaubert M, Thomas P, Boniface S, Raoult D, Rolain JM. *Acetobacter indonesiensis* pneumonia after lung transplant. *Emerg Infect Dis*. 2008;14:997–8. <http://dx.doi.org/10.3201/eid1406.071236>
3. Kohlmann R, Barenberg K, Anders A, Gatermann SG. *Acetobacter indonesiensis* bacteremia in child with metachromatic leukodystrophy. *Emerg Infect Dis*. 2016;22:1681–3. <http://dx.doi.org/10.3201/eid2209.160566>
4. Price MN, Dehal PS, Arkin AP. FastTree 2—approximately maximum-likelihood trees for large alignments. *PLoS One*. 2010;5:e9490. <http://dx.doi.org/10.1371/journal.pone.0009490>
5. Cole JR, Wang Q, Fish JA, Chai B, McGarrell DM, Sun Y, et al. Ribosomal Database Project: data and tools for high throughput rRNA analysis. *Nucleic Acids Res*. 2014;42(D1):D633–42. <http://dx.doi.org/10.1093/nar/gkt1244>
6. Edgar RC. MUSCLE: multiple sequence alignment with high accuracy and high throughput. *Nucleic Acids Res*. 2004;32:1792–7. <http://dx.doi.org/10.1093/nar/gkh340>



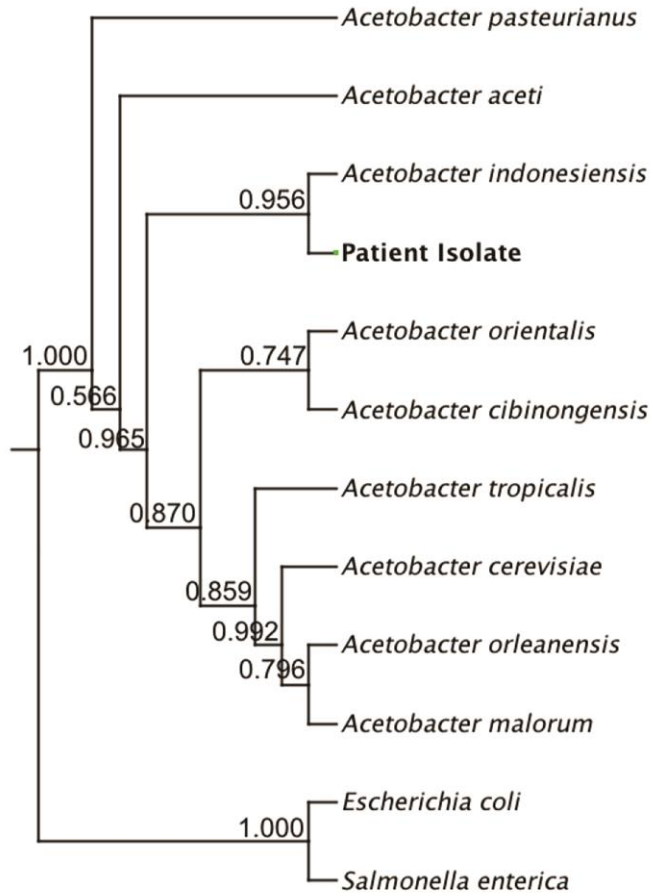

Technical Appendix Figure 1. Phylogenetic tree showing the position of the patient isolate. The numbers on the branches are local support values to estimate the reliability of each split in the tree.



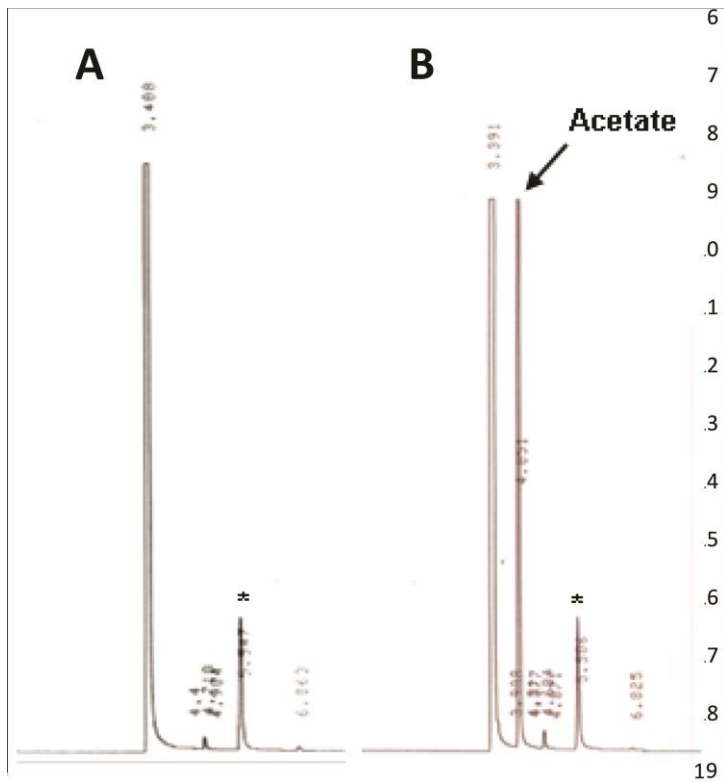

Technical Appendix Figure 2. Short chain fatty acid analysis using gas chromatography of *Acetobacter indonesiensis* grown at 30°C for 48 hours in tryptic soy broth containing A) no ethanol and B) 5% ethanol. Acetate peak labeled on chromatogram. *Internal standard peak.

Technical Appendix Table. Antibiotic susceptibility testing results (KB zone diameters).

Antimicrobial drug	mm
Amikacin	12
Amoxicillin/clavulanic acid	10
Ampicillin	6
Aztreonam	6
Cefepime	6
Cefotetan	6
Ceftadazime	6
Ceftriaxone	18
Cephalothin	6
Chloramphenicol	6
Ciprofloxacin	6
Colistin	6
Ertapenem	6
Gentamicin	10
Imipenem	14
Levofloxacin	6
Meropenem	6
Minocycline	30
Nitrofurantoin	6
Piperacillin	7
Tetracycline	34
Thiosulfil/Sulfamethizole	6
TMP/SMX	6
Tobramycin	10